



Valentino's Syndrome: A Life-Threatening Mimic of Acute Appendicitis

Andrea Austin*

Department of Emergency Medicine, Naval Medical Center San Diego, USA

Abstract

Perforated ulcers are a rare cause of abdominal pain, and may not be considered when pain is localized to the right lower quadrant (RLQ). This case highlights an unusual presentation of a perforated duodenal ulcer that presented with RLQ pain, which has been described as Valentino's Syndrome. Valentino's Syndrome occurs when gastric or duodenal fluids collect in the right paracolic gutter causing focal peritonitis and RLQ pain. This case highlights that perforated ulcers, while an uncommon cause of RLQ pain, must remain on the differential of any patient that has an abdominal examination consistent with peritonitis.

Keywords: Valentino's syndrome; Acute appendicitis

Introduction

Approximately 6 million people in the United States have Peptic Ulcer Disease (PUD) with an annual direct cost estimate of \$3.1 billion [1]. *Helicobacter pylori* infection and nonsteroidal anti-inflammatory drug (NSAID) use are considered the two main causes. With improved understanding of the pathogenesis of PUD and improved treatment with antibiotics, proton pump inhibitors (PPIs), avoidance of NSAIDs and advanced endoscopy techniques, the incidence of complications from PUD requiring surgical intervention has decreased to approximately 11% [2]. While a rare event, ulcer perforation is associated with high mortality at 10.6%, and Emergency Physicians must remain vigilant [2]. This case highlights Valentino's Syndrome, in which the patient presents with pain in the right lower quadrant of the abdomen due to perforation of a duodenal ulcer through the retroperitoneum [3,4,5].

Case Presentation

An eighteen-year-old woman presented to the Emergency Department with a one-day history of right lower quadrant pain (RLQ). She described the pain as constant with an acute worsening approximately three hours prior to arrival. The pain was sharp, 10/10 in intensity, and associated with diaphoresis, nausea, vomiting, and anorexia. She reported taking Ibuprofen for her symptoms, which provided little relief. She denied a history of dysuria, change in vaginal discharge, or being sexually active. She was seen by her primary care physician twelve days prior with similar complaints, where she was diagnosed with gastritis and prescribed Ranitidine 150mg twice daily and Ondansetron 4mg as needed for her symptoms.

On physical exam the patient's vital signs were temperature 98.0°F, pulse 85, blood pressure 128/72, respiratory rate 18, and pulse oximetry 98% on room air. She was well-nourished but in obvious distress from pain. Abdominal examination revealed tenderness over McBurney's point with focal peritonitis. Pelvic exam was unremarkable, with normal discharge and without cervical motion tenderness or adnexal masses or tenderness.

Laboratory data was remarkable for a negative urine HCG. Urinalysis showed small leukocyte esterase, but was nitrite negative and without hematuria or pyuria on microscopic analysis. Her white blood cell count was 6,200 mcl and the remainder of her complete blood count and chemistry panel were normal. Serum lactate was 0.96 mEq/L. Liver function tests showed an elevated LDH of 519 U/L, normal bilirubin and transaminases. Lipase was elevated at 87 U/L.

The time course of symptoms and the degree of distress initially led the Emergency Physician to consider ovarian torsion, but pelvic examination and bimanual examination were normal, thus a CT of the abdomen/pelvis was ordered. The study was protocol for appendicitis (intravenous contrast only). This study revealed pneumoperitoneum centered within the greater sac of the upper

OPEN ACCESS

*Correspondence:

Andrea Austin, Department of
Emergency Medicine, Naval Medical
Center San Diego, 34800 Bob Wilson
Dr, San Diego, CA 92134, USA, Tel:
619 6234 073;
E-mail: andreaaustinmd@gmail.com

Received Date: 23 Jun 2016

Accepted Date: 10 Aug 2016

Published Date: 25 Aug 2016

Citation:

Andrea Austin. Valentino's Syndrome:
A Life-Threatening Mimic of Acute
Appendicitis. *Ann Clin Case Rep.* 2016;
1: 1100.

Copyright © 2016 Andrea Austin. This
is an open access article distributed
under the Creative Commons Attribution
License, which permits unrestricted
use, distribution, and reproduction in
any medium, provided the original work
is properly cited.

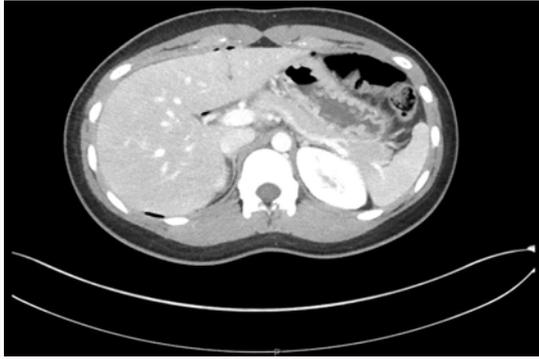

Figure 1: Axial CT image demonstrating free air (arrows) in superior abdomen.

anterior abdomen and free fluid in the pelvis (Figures 1 and 2). This was favored to be secondary to a perforated duodenal ulcer and General Surgery was emergently consulted. Rectal examination was then performed, which demonstrated brown Guaiac negative stool.

The patient was admitted to the General Surgery service and underwent an exploratory laparoscopy. She was found to have a small, perforated ulcer in the first portion of her duodenum which was repaired with a tongue of omentum, known as a Graham patch [7]. Her postoperative course was uneventful. Serologic testing for *Helicobacter pylori* antibody was significantly elevated at 2.8, U/ml, indicating an active infection, and her gastrin level was normal. She was treated for *Helicobacter pylori* with Amoxicillin/Clarithromycin/Bismuth and was discharged on postoperative day three. Four weeks later, upon completion of triple therapy, she underwent an upper endoscopy, which showed chronic gastritis. Biopsies with immunohistochemical staining and Campylobacter-like Organism test were negative for *Helicobacter pylori*, indicating eradication of disease.

Discussion

Valentino's Syndrome occurs when gastric or duodenal fluids collect in the right paracolic gutter causing focal peritonitis and RLQ pain [3-5]. The syndrome is named after the 1920's silent film star Rudolph Valentino. In 1926, Valentino collapsed in a New York City hotel and underwent surgery for presumed appendicitis at New York Polytechnic Hospital. At the time he was found to have a perforated ulcer. Postoperatively, he developed peritonitis, multiple organ system dysfunction and died several days later [8]. His case gained significant notoriety due to his fame at the time, and has since become a cautionary tale to medical students and residents.

Gastric and duodenal ulcers are often collectively referred to as PUD because of the similarity in their pathogenesis and treatment. *Helicobacter pylori* and NSAIDs contribute the most to PUD. Complications from PUD include hemorrhage, obstruction, cancer, and perforation. A better understanding of the risk factors for PUD has led to a significant decrease in complications of the disease. Total admissions for PUD have decreased by almost 30% since the 1990's [2]. The percentage of patients who require emergent surgery for complicated disease has decreased, to approximately 11% [2]. Perforation has the highest mortality rate of any complication of ulcer disease, approaching 15% [2]. Despite a decrease in reported ulcer-related mortality, from 3.9% in 1993 to 2.7% in 2006, over 4,000 estimated deaths are caused by PUD each year.



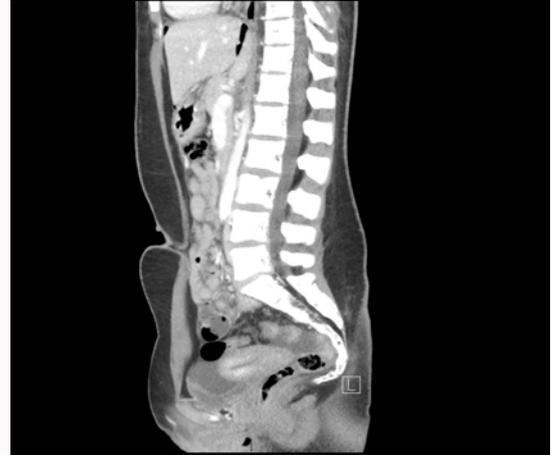

Figure 2: Sagittal CT image demonstrating free air (arrows) free fluid (asterisk) in abdomen.

Perforation of an anterior duodenal ulcer allows for free communication of duodenal and gastric contents into the peritoneal cavity. These contents will collect in dependent portions of the peritoneum, which is often the RLQ [3]. If the patient seeks medical attention early in the course of the disease, he or she may have poorly localized pain. Localized pain to the RLQ can mimic acute appendicitis so closely that surgical exploration without imaging has led to the diagnosis being made intra-operatively [3]. As time passes, this can progress to focal tenderness, as in this case, or to generalized peritonitis. Initial imaging other than CT may demonstrate free fluid around a normal appendix on ultrasound and free air around the kidney or "veiled kidney sign" on abdominal radiographs [9]. This patient was hemodynamically stable with focal peritonitis consistent with a surgical abdomen with the diagnosis made on CT imaging.

Definitive treatment for a perforated duodenal ulcer is surgical. This patient underwent a laparoscopic Graham patch repair and had an uneventful postoperative course. According to primary care notes, she reported several weeks of abdominal pain, likely a result of gastritis/PUD, presumably from her *Helicobacter pylori* infection. Treatment with NSAIDs may have exacerbated her disease, leading to her complication of perforation. Given her age, Zollinger-Ellison Syndrome, a Gastrin-secreting tumor, most commonly found in the exocrine pancreas, was also on the differential. However, a serum gastrin level was obtained which was normal, effectively ruling out this disease.

Conclusion

While relatively rare, especially in young people, perforated gastric and duodenal ulcers have a high morbidity and mortality. Air and liquid from perforated viscous can track to various locations in the abdomen. Thus, in any patient with a peritoneal exam, regardless of the location of this pain, perforated ulcer should remain on the differential.

References

1. Sandler RS, Everhart JE, Donowitz M, Adams E, Cronin K, Goodman C. The burden of selected digestive diseases in the United States. *Gastroenterology*. 2002; 122: 1500-1511.
2. Wang YR, Richter JE, Dempsey DT. Trends and outcomes of hospitalizations for peptic ulcer disease in the United States, 1993 to 2006. *Ann Surg*. 2010; 251: 51-58.

3. Mahajan PS, Abdalla MF, Purayil NK. First Report of Preoperative Imaging Diagnosis of a Surgically Confirmed Case of Valentino's Syndrome. *J Clin Imaging*. 2014; 4: 28.
4. Wijegoonewardene SI, Stein J, Cooke D, Tien A. Valentino's syndrome a perforated peptic ulcer mimicking acute appendicitis. *BMJ Case Rep*. 2012.
5. Hsu CC, Liu YP, Lien WC, Lai TI, Wang HP. A pregnant woman presenting to the ED with Valentino's syndrome. *Am J Emerg Med*. 2005; 23: 217-218.
6. Graham R. The treatment of perforated duodenal ulcers. *Surg Gynec Obstet*. 1937. 64: 235-238.
7. Valentino Loses Battle With Death: Greatest of Screen Lovers Fought Valiantly For Life *The Plattsburgh Sentinel*. 1926:1.
8. Wang HP, Su WC. Images in clinical medicine. Veiled right kidney sign in a patient with Valentino's syndrome. *N Engl J Med*. 2006; 354: e9.